Translational Psychiatry Laboratory Cognitive Neurobiology Division Neurobiology Research Centre NIMHANS Bangalore, India

Aditya Hegde OCD Clinic Department of Psychiatry National Institute of Mental Health & Neurosciences (NIMHANS) Bangalore, India

> Anushree Bose Sunil V. Kalmady Translational Psychiatry Laboratory Cognitive Neurobiology Division Neurobiology Research Centre NIMHANS Bangalore, India

Ganesan Venkatasubramanian, Additional Professor & Wellcome Trust/DBT India Alliance Senior Fellow OCD Clinic Department of Psychiatry National Institute of Mental Health & Neurosciences (NIMHANS) Bangalore, India

> Translational Psychiatry Laboratory Cognitive Neurobiology Division Neurobiology Research Centre NIMHANS Bangalore, India

Y.C. Janardhan Reddy OCD Clinic Department of Psychiatry National Institute of Mental Health & Neurosciences (NIMHANS) Bangalore, India

\* Corresponding author. Department of Psychiatry, National Institute of Mental Health & Neurosciences (NIMHANS), Bangalore, India. Tel.: +91 80 26995366. *E-mail address:* venkat.nimhans@yahoo.com

> Received 26 November 2014 Available online 20 January 2015

http://dx.doi.org/10.1016/j.brs.2014.12.003

#### References

- de Wit SJ, de Vries FE, van der Werf YD, et al. Presupplementary motor area hyperactivity during response inhibition: a candidate endophenotype of obsessive-compulsive disorder. Am J Psychiatry 2012;169:1100–8.
- [2] Hsu TY, Tseng LY, Yu JX, et al. Modulating inhibitory control with direct current stimulation of the superior medial frontal cortex. Neuroimage 2011;56: 2249–57.
- [3] Nachev P, Kennard C, Husain M. Functional role of the supplementary and presupplementary motor areas. Nat Rev Neurosci 2008;9:856–69.
- [4] Maltby N, Tolin DF, Worhunsky P, O'Keefe TM, Kiehl KA. Dysfunctional action monitoring hyperactivates frontal-striatal circuits in obsessivecompulsive disorder: an event-related fMRI study. Neuroimage 2005;24: 495–503.
- [5] Berlim MT, Neufeld NH, Van den Eynde F. Repetitive transcranial magnetic stimulation (rTMS) for obsessive-compulsive disorder (OCD): an exploratory meta-analysis of randomized and sham-controlled trials. J Psychiatr Res 2013;47:999–1006.
- [6] Nitsche MA, Cohen LG, Wassermann EM, et al. Transcranial direct current stimulation: state of the art 2008. Brain Stimul 2008;1:206–23.
- [7] Brunelin J, Mondino M, Gassab L, et al. Examining transcranial direct-current stimulation (tDCS) as a treatment for hallucinations in schizophrenia. Am J Psychiatry 2012;169:719–24.

- [8] Brunoni AR, Amadera J, Berbel B, Volz MS, Rizzerio BG, Fregni F. A systematic review on reporting and assessment of adverse effects associated with transcranial direct current stimulation. Int J Neuropsychopharmacol 2011;14: 1133–45.
- [9] Rubia K, Lee F, Cleare AJ, et al. Tryptophan depletion reduces right inferior prefrontal activation during response inhibition in fast, event-related fMRI. Psychopharmacology (Berl) 2005;179:791–803.
- [10] Meherwan Mehta U, Agarwal SM, Kalmady SV, et al. Enhancing putative mirror neuron activity with magnetic stimulation: a single-case functional neuroimaging study. Biol Psychiatry 2013;74:e1–2.

# Sustained Effects of a Neural-based Intervention in a Refractory Case of Tourette Syndrome

Dear Editor:

There are only a few treatments available for Tourette syndrome (TS). These treatments frequently do not work in patients with moderate to severe TS [1]. Neuroimaging studies show a correlation between tics severity and increased activation over motor pathways, along with reduced activation over the control areas of the cortico-striato-thalamo-cortical circuits [2]. Moreover, the temporal pattern of tic generation suggests that cortical activation especially in the SMA precedes subcortical activation [3]. Following this assumption, here we explored the brain effects of 10-daily sessions of cathodal transcranial Direct Current Stimulation (tDCS) delivered over the pre-SMA in a patient with refractory and severe TS and also assessed whether those changes were long lasting (up to 6 months).

## **Case presentation**

A 16-year old boy, with simple and complex vocal and motor tics, diagnosed with severe refractory TS (age-of-onset 6 years old), was referred by a neurologist to non-invasive brain stimulation treatment as a compassionate treatment given the failure of other treatments. Since the age of seven, this patient had experienced a series of unsuccessful treatments, including several pharmacological interventions alone or in combination with speech and cognitivebehavioral therapies. Upon enrollment, he was on stable medication (Pimozide (4 mg), trihexyphenidyl HCl (2 mg) and Clonidine (0.15 mg)) for the past three years, and had mildly responded to Cognitive Behavioral Therapy [4]. At the start of the trial, the patient scored 36 in tic severity and 76 in the total score of YGTSS. The patient received 10-daily sessions (1.425 mA for 30 min) of cathodal tDCS over the pre-SMA (25 cm<sup>2</sup>), with a right deltoid muscle reference (100 cm<sup>2</sup>). The present electrode montage and parameters of stimulation focalize tDCS effects over the pre-SMA and avoid current intensities that could cause significant skin irritation [5]. tDCS was delivered by a battery driven Eldith Stimulator DC+ (Neuroconn, Germany) using saline-soaked sponge electrodes. Each daily session of cathodal tDCS was performed at approximately the same time in the afternoon, and the patient was asked to remain comfortably seated during the entire session. Assessments were conducted prior to the intervention (T0), at the end of the first (T1) and second (T2) weeks of cathodal tDCS, and then followed up until 6 months (T7) after the intervention. fMRI scan were performed before and immediately after the 10 daily sessions of tDCS intervention. Resting state fMRI data were acquired on a clinical approved Siemens Trio Tim 3T, pre-processed and processed as previously described [6]. The resulting Z-score maps for each component were subtracted (TO and T2) and the results were considered significant if Z-scores

CrossMark

differences were above 2.25 with a minimum cluster size of 200 voxels. The study started after local ethical committee approval (School of Psychology, University of Minho, Portugal) and was in accordance with the Declaration of Helsinki. Both parents gave written informed consent prior to commencement of treatment. Informed assent was also provided by the patient.

10 sessions of cathodal tDCS were well tolerated in a severe case of TS. After the first week of cathodal TDCS (T1), total tic severity decreased by 22%, with a global decrease in the YGTSS (Tic severity + Deficit) of 23%. At the end of tDCS week 2 (T2) tic severity decreased by 41%, with a global score decrease of 46%. At the 3 and 6 month follow up (T6 and T7), the tic severity and the global score were still decreased 39% and 44%, respectively, when comparing to the baseline. The tic decreases during the first week were mainly on the verbal component (40% reduction compared to 9% in motor). At the end of the second week of cathodal tDCS there was a decrease of 40% in verbal and 42% in motor tics. At the 3 and 6 months follow up, verbal tics were still decreased by 47% and motor by 33%. These results reflect clinically significant reduction in both motor and phonic tics, with the overall rating of the patient moving from the severe category to mild. The present case report suggests but certainly does not prove, that 10-sessions of cathodal tDCS applied bilaterally over the pre-SMA might be effective in decreasing both motor and vocal tics in a resilient case of TS. Moreover, improvements were apparent up to 6 months after cathodal tDCS has ended.

The resting state fMRI showed that after cathodal tDCS, activity decreased in the left precentral region and in the left cerebellum of the sensorimotor resting state network.

10 sessions of cathodal tDCS decreased the activity in the left precentral region of the sensorimotor resting state network. In fact, previous studies have found that increased activation in the sensorimotor region is associated with symptom severity in several movement disorders [7]. A decrease in the activation of the left cerebellum was also evident. The cerebellum has been reported in the literature, as being more activated in TS patients, with spiking activity just prior to the tic occurrence [8]; overlapping in time with abnormal discharges in the primary motor area. If those two areas function as a "gating mechanism" in order to release tic movement, the down regulation of these two areas by cathodal tDCS may explain the clinical improvement.

Given the long-lasting effects of our intervention in a subject non-responsive to several treatments in addition to the neuroimaging findings, it is conceivable to assume that cathodal tDCS induced significant neuroplastic changes in these neural circuits; providing the initial support for further investigation of this potential intervention as a clinical treatment for refractory TS. Due to the uncontrolled design of the present case report, future systematic studies are needed in order to test this hypothesis, especially as tic symptoms wax and wane over time, particularly in adolescence. In fact most patients with tics at age 12 do not have tics as adults. Thus the improvements in this patient may simply reflect the normal spontaneous fluctuations of TS.

Study funding: This work was supported by the Portuguese Foundation for Science and Technology (FCT) with two individual grants (SFRH/BPD/86041/2012 and SFRH/ BPD/86027/2012).Disclosure: The authors report no disclosures relevant to the manuscript.

Sandra Carvalho Spaulding Neuromodulation Center, Department of Physical Medicine and Rehabilitation, Spaulding Rehabilitation Hospital, Boston, MA, USA

> Massachusetts General Hospital, Harvard Medical School, Boston, MA, USA

Neuropsychophysiology Laboratory, CIPsi, School of Psychology (EPsi), University of Minho, Campus de Gualtar, 4710-057 Braga, Portugal

Óscar F. Gonçalves Spaulding Neuromodulation Center, Department of Physical Medicine and Rehabilitation, Spaulding Rehabilitation Hospital, Boston, MA, USA

> Massachusetts General Hospital, Harvard Medical School, Boston, MA, USA

Neuropsychophysiology Laboratory, CIPsi, School of Psychology (EPsi), University of Minho, Campus de Gualtar, 4710-057 Braga, Portugal

Department of Counseling and Applied Educational Psychology, Bouvé College of Health Sciences, Northeastern University, Boston, USA

José Miguel Soares

Life and Health Sciences Research Institute (ICVS), School of Health Sciences, University of Minho, Campus Gualtar, 4710-057 Braga, Portugal

ICVS/3B's – PT Government Associate Laboratory, Braga/Guimarães, Portugal

Clinical Academic Center – Braga, Braga, Portugal

Adriana Sampaio Fernando Macedo Neuropsychophysiology Laboratory, CIPsi, School of Psychology (EPsi), University of Minho, Campus de Gualtar, 4710-057 Braga, Portugal

Felipe Fregni Spaulding Neuromodulation Center, Department of Physical Medicine and Rehabilitation, Spaulding Rehabilitation Hospital, Boston, MA, USA

> Massachusetts General Hospital, Harvard Medical School, Boston, MA, USA

## Jorge Leite

Spaulding Neuromodulation Center, Department of Physical Medicine and Rehabilitation, Spaulding Rehabilitation Hospital, Boston, MA, USA

> Massachusetts General Hospital, Harvard Medical School, Boston, MA, USA

Neuropsychophysiology Laboratory, CIPsi, School of Psychology (EPsi), University of Minho, Campus de Gualtar, 4710-057 Braga, Portugal

 Corresponding author. Spaulding Neuromodulation Center, Department of Physical Medicine and Rehabilitation, Spaulding Rehabilitation Hospital, Harvard Medical School, 79/96 13th Street, Charlestown, MA, USA. Tel.: +1 6179526152. *E-mail address:* scarvalho@partners.org

> Received 16 December 2014 Available online 20 January 2015

http://dx.doi.org/10.1016/j.brs.2014.12.008

## References

 Guo JN, Kothari JS, Leckman JF, Ostroff RB. Successful treatment of Tourette syndrome with electroconvulsive therapy: a case report. Biol Psychiatry; 2014 [Epub ahead of print]. CrossMark

- [2] Wang Z, Maia TV, Marsh R, Colibazzi T, Gerber A, Peterson BS. The neural circuits that generate tics in Tourette's syndrome. Am J Psychiatry 2011;168(12): 1326–37.
- [3] Neuner I, Werner CJ, Arrubla J, et al. Imaging the where and when of tic generation and resting state networks in adult Tourette patients. Front Hum Neurosci 2014;8:362.
- [4] Lavoie ME, Imbriglio TV, Stip E, O'Connor KP. Neurocognitive changes following cognitive-behavioral treatment in Tourette syndrome and Chronic Tic Disorder. Int J Cogn Ther 2011;4(1):34–50.
- [5] Nitsche MA, Cohen LG, Wassermann EM, et al. Transcranial direct current stimulation: state of the art 2008. Brain Stimul 2008;1(3):206–23.

[6] Soares JM, Sampaio A, Marques P, et al. Plasticity of resting state brain networks in recovery from stress. Front Hum Neurosci 2013;7(919).

- [7] Rickards H. Functional neuroimaging in Tourette syndrome. J Psychosom Res 2009;67(6):575–84.
- [8] McCairn KW, Iriki A, Isoda M. Global dysrhythmia of cerebro-basal gangliacerebellar networks underlies motor tics following striatal disinhibition. J Neurosci 2013;33(2):697–708.

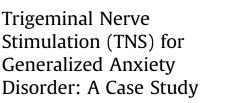

## Dear Editor,

Generalized anxiety disorder (GAD) [1] presents with an overall prevalence of 4–7%. Although available treatment is effective in many patients, treatment-resistance and low adherence due to adverse effects are some issues that compromise optimal treatment. In fact about 25% of patients reportedly fail to respond to treatment [2,3]. Brain stimulation techniques have shown promising results for anxiety symptoms [4,5]. Following previous results of different neuromodulation strategies, Trigeminal Nerve Stimulation (TNS) may also be able to exert anxiolytic effects in the clinical scenario. TNS is a non-invasive strategy based on the application of an low-energy electric signal to stimulate branches of the trigeminal nerve with further propagation of the stimuli toward brain areas related to mood and anxiety symptoms [6]. TNS has been reported to reduce anxiety symptoms in patients with a primary diagnosis of major depression [7] but has not been previously examined as a treatment for primary GAD.

Here, we describe the management of a 39-year-old female patient diagnosed with GAD accordingly to DSM-V criteria. The patient did not present with any psychiatric comorbidity at clinical evaluation. Moreover, no other psychiatric history was reported rather than the development of anxiety symptoms over the last three years. During this period the patient failed to respond to different adequate pharmacological protocols (such as venlafaxine, sertraline, fluoxetine and escitalopram). Considering the severity of her symptoms and lack of clinical response to pharmacotherapy, a experimental TNS protocol was started after written informed consent was provided utilizing IRB-approved materials and procedures. The patient was not under any pharmacological approach at the time she underwent the experimental protocol.

Ten consecutive daily TNS sessions (except for weekends) were performed. Electric stimulation was performed at 120 Hz with a pulse wave duration of 250  $\mu$ s for 30 min per day. The 25 cm<sup>2</sup> conductive rubber electrodes were wrapped in cotton material, which was moistened with saline so as to reduce impedance. For assessment of anxiety symptoms we used the Generalized Anxiety Disorder 7-item scale (GAD-7) and the Hamilton Anxiety Rating Scale (HARS). We also assessed cognitive functions with the Montreal Cognitive Assessment (MoCA). At the end of the experimental protocol, Ms. E presented with symptomatic remission of her symptoms. Cognitive function exhibited a minor improvement (from 25 at baseline to 27 at final outcome) as assessed by MoCA. Anxiety symptoms substantially improved during the 10-day treatment course (reduction of 93.7% and 88.3% according to GAD-7 and HARS, respectively) and remained stable during one-month followup (Fig. 1).

Zwanzger et al. and Pallanti et al. reviewed the use of transcranial magnetic stimulation (TMS) to treat anxiety symptoms, with interesting positive results. Improvements were observed on anxiety symptoms in panic disorder with depression and treatment-resistant depression [4,5]. Trigeminal nerve stimulation may modulate brain activity through bottom-up mechanisms by stimulating a cranial nerve whose nuclei lie in the brain stem, and which, in turn, make extensive connections to the limbic cortex and monoaminergic nuclei. There are a growing number of publications on the use of TNS for psychiatric disorders [6–8].

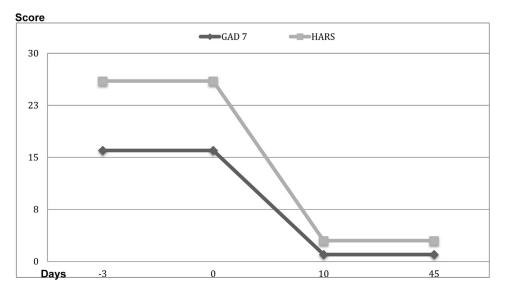

Figure 1. Clinical assessment at baseline, 10 days and 40 days follow up. GAD-7: Generalized Anxiety Disorder clinical scale; HARS Hamilton Anxiety Rating Scale. Treatment was administered during the period from Day 0 to Day 10; Day 45 measurements show continued remission one month after the last treatment administration.