

FACULDADE DE MEDICINA DA UNIVERSIDADE DE COIMBRA

TRABALHO FINAL DO 6° ANO MÉDICO COM VISTA À ATRIBUIÇÃO DO GRAU DE MESTRE NO ÂMBITO DO CICLO DE ESTUDOS DE MESTRADO INTEGRADO EM MEDICINA

RITA DO ESPÍRITO SANTO CARVALHO

DIAGNOSING HUMAN ALBINISM: STRUCTURAL AND FUNCTIONAL MRI

ARTIGO CIENTÍFICO

ÁREA CIENTÍFICA DE NEUROFTALMOLOGIA

TRABALHO REALIZADO SOB A ORIENTAÇÃO DE: PROF. MIGUEL CASTELO-BRANCO DR. GIL CUNHA

SETEMBRO/2012

INDEX

DIAGNOSING HUMAN ALBINISM: STRUCTURAL AND FUNCTIONAL MRI

	AUTHORS	2
	ABSTRACT	2
	KEYWORDS	2
	INTRODUCTION	3
	METHODS	4
	Ethics Statement	4
	Subjects	4
	Stimulus	5
	Functional Magnetic Resonance Imaging	5
	VEP Recordings	6
	Data Analysis	6
	RESULTS	7
	DISCUSSION	9
	CONCLUSIONS	9
	ACKNOWLEDGMENTS	10
	CONFLICT OF INTEREST	10
	REFERENCES	11
	IMAGES	13
Al	PPENDIX	21

THE JOURNAL OF NEUROLOGY – INSTRUCTIONS FOR AUTHORS

DIAGNOSING HUMAN ALBINISM: STRUCTURAL AND FUNCTIONAL MRI

Functional Magnetic Imaging: a precise method to diagnose albinism in comparison with

structural and visual evoked potential techniques

Rita Carvalho,¹ Gil Cunha,^{2,3} Carlos Casimiro,² Aldina Reis¹, Catarina Mateus¹, Eduardo Silva,⁴ Miguel Castelo-Branco^{1,3}

- 1. Universidade de Coimbra IBILI / Faculdade de Medicina Azinhaga Santa Comba, Celas 3000-548 Coimbra
- 2. Neuroradiologia Hospitais da Universidade de Coimbra Praceta Prof. Mota Pinto 3000-075, Coimbra, Portugal
- Rede Nacional de Imagiologia Funcional Cerebral Edifício ICNAS (Área Ressonância); Azinhaga de Santa Comba, Coimbra, Portugal
- 4. Serviço de Oftalmologia Hospitais da Universidade de Coimbra Praceta Prof. Mota Pinto 3000-075, Coimbra, Portugal

Adress for correspondence: mcbranco@fmed.uc.pt, tel. + 351 239 480261 fax 351 239 480117

ABSTRACT

Albinism is a genetically determined disorder of melanin synthesis. An abnormal crossing at the optic chiasm of part of the fibers originating in the temporal retina occurs specifically in this condition.

In this study, we test if fMRI provides a time-effective protocol for diagnosis at an individual level and if it's useful in the characterization of abnormal development of visual organization in a pediatric population as a possible advantageous alternative to the classical VEP neurophysiological method. We performed structural analysis of the optic chiasm in 7/8 albino subjects and age-matched controls and compared results between the VEP and fMRI protocols in 8/8 albino subjects. We found significant changes in configuration of the optic chiasm with the albino subjects showing lower chiasmatic width when compared to controls. With the fMRI protocol we were able to clearly diagnose all of our 8 albino subjects in contrast with the VEP protocol only 5 were conclusively diagnosed. We also found that the fMRI method yields more clearcut asymmetric indexes. We conclude that fMRI provides a clear, simple and straight forward strategy for the precise mapping of abnormal decussation and diagnosis of albinism.

KEYWORDS

Albinism; fMRI; VEP; diagnostic method

INTRODUCTION

Albinism is a heterogeneous group of melanin synthesis disorders in which both eyes and high level visual system are severely affected. Prevalence varies worldwide but has been estimated to be 1/17000. The clinical spectrum of oculocutaneous albinism (OCA) ranges in four subtypes: OCA1A being the most severe type with a complete lack of melanin production while OCA1B, OCA2, OCA3 and OCA4 are milder forms that show some pigment accumulation over time [7]. Another type is ocular albinism (OA). The different mutations associated are thought to act through a common pathway involving reduced melanin synthesis in the retina during development to produce the ocular and neuroanatomical abnormalities found. The lack of melanin alters the visual system development which translates into a misrouting of the fibers originating in the temporal retina to the contralateral thalamus and visual cortex. Transgenic animals expressing a functional tyrosinase gene on an albino genetic background display a correction of all these abnormalities, implicating a functional role for tyrosinase in normal retinal development (Giménez et al, 2004 [6]). Another study has proven that albino mutations associated with more severe deficits in melanin, and hence lower pigmentation levels, cause a greater shift in the line of decussation into the temporal retina. Thus a great interindividual variability of the extent in the decussation line shift is known to exist (von dem Hagen et al., 2007 [18]).

The misrouting of the optic nerves fibres causes the visual cortex to receive an abnormal input, which is clinically used to help diagnosing albinism, traditionally assessed by visual evoked potentials (VEP), and also means that albinism can provide a model for investigating self-organising patterns of the human cortex (Hoffmann et al, 2006[9]).

The phenotypic evaluation alone is seldom sufficient for definitive diagnosis since there is a wide spectrum of pigmentation levels and other symptoms, like macular hypoplasia; hypopigmentation; iris transillumination; nystagmus; reduced visual acuity; etc, each of which are rather non specific because they can also be present in patients that do not have albinism.

The standard albino-VEP paradigm is based on the rationale that in albinism, the polarities of the interhemispheric difference VEPs obtained for left and right eye stimulation are inverted because each eye predominantly projects to the contralateral hemisphere. Apkarian et al reported a 100% accuracy in albino misrouting detection with zero false positives, detected with the mode of stimulus known as pattern onset.

Since von dem Hagen et al (2005)[19] has reported a regionally specific decrease in grey matter volume at the occipital poles in albinism, it would be important to compare the functional and structural changes in each individual. The former can be assessed with functional magnetic resonance imaging (fMRI), another technique that could be potentially be used for means of diagnosis. In this case, it has been suggested that fMRI might be more successful in some cases when the extent of the misrouting is smaller (von dem Hagen et al, 2008 [17]).

Our work aims to compare the two different techniques, VEP, structural MRI at the chiasma level and fMRI, in diagnosis and assessment of functional and structural changes in albinism. We did therefore investigate the feasibility and diagnostic yield of structural and visual fMRI in a pediatric population. We seek to prove MRI and/or fMRI can provide time-efficient protocols for individual diagnosis and characterization of abnormal development of visual organization in a pediatric population and yield advantageous alternatives to the classical VEP neurophysiological method.

METHODS

Ethics Statement

The study was conducted in accordance with the Declaration of Helsinki and all procedures were reviewed and approved by the Ethics Commissions of the Faculty of Medicine of the University of Coimbra (Comissão de Ética da Faculdade de Medicina de Coimbra) and of the Children's Hospital of Coimbra (Comissão de Ética do Centro Hospitalar de Coimbra). Written informed consent was obtained from participants older than 18 years of age and from the parents/guardians in the case of participants younger than 18 years of age. Children and adolescents younger than 18 years of age gave written or oral informed consent.

Subjects

Patients with albinism (ocular or oculocutaneous) were referred to by the Ophthalmology Department of Hospital Universitário de Coimbra. For the control group, participants were recruited from a local school. Twenty-four individuals participated in this study: 8 children with albinism (mean age 10, range: 7-16 years) and 16 control subjects. Seven (7) children with albinism and 14 age-matched control subjects have undergone structural MRI at 3T, without sedation.

FMRI was performed in the 8 albinos and in 2 control subjects. Those 8 albino subjects also underwent VEP protocol.

The first of our albino subjects has undergone a different fMRI protocol (hemi-field stimulation instead of full-field) and although the albino pattern was evident, the data was not used to compute the asymmetry index of our group analysis.

Stimulus

Stimuli were high-contrast checkerboards, with a central fixation cross. The software used to create the stimulus was Psychophysics MatLab Toolbox .

We uses Pattern-onset stimulus configurations because they are reported in the literature [2;8;11;12;13;17] to overcome nystagmus, a feature present in variable degree in all our albino subjects.

Full-field monocular pattern-onset stimulation was presented as repeating blocks of 16s ON and 16s OFF of counterphasing checks reversing at a frequency of 1Hz. Pattern element size was 60 min.

Luminances of alternating bright and dark sections were chosen such that the mean luminance of the stimulus was the same as that of the neutral gray background. Contrast between the checkers was 98%.

For monocular stimulation the contralateral eye was covered with an eye patch.

Functional Magnetic Resonance Imaging

Scanning was performed on a 3T Siemens TimTrio scanner at the Portuguese Brain Imaging Network, using a 12-channel birdcage head coil. Visual stimulus presented on a projector (Silent Vision Model SV-6011 System, Avotec Inc. Fla, United States).

Sequences included T1-weighted 3D MPRAGE and two visual fMRI runs with monocular stimulation (one run for each eye) for a total scanning time under 12 minutes.

MP RAGE : acquired 160 sagittal slices to cover the whole brain (slice thickness 1.00 mm), with an in-plane image matrix of 256 x 256 voxels, with isotropic resolution of 1x1x1mm3, repetition time (TR) 2.3 s, echo time (TE) 2.98 ms with a 256x256 matrix, flip angle (FA) 9 deg; total acquisition time of 5 minutes and 21 seconds. fMRI: acquired 26 sagittal slices to cover the occipital lobes (slice thickness 2.50 mm), with an in-plane image matrix of 256 x 256 voxels, with voxel size of 2x2x2.5mm3, repetition time (TR) 2.0 s, echo time (TE) 39 ms, flip angle (FA) 90 deg; total acquisition time of 3 minutes and 8 seconds.

Each eye was stimulated separately, using a full-field pattern-onset checkerboard stimulus, in a block design, shown to generate symmetrical activation in healthy volunteers. Activation maps are calculated online and assessed for the presence of the typical albino pattern. Later, asymmetry indexes are calculated by comparing the size of clusters activated in each hemisphere.

VEP Recordings

Our VEP were recorded with 5 Ag/Cl surface electrodes, positioned posteriorly in a line placed 1/10th of the nasion-inion distance above the inion. The central Oz electrode was placed at the midline, with the other electrodes at lateral spacings of 3 cm to the left and right of the midline. These were referred to Fz reference electrode. A ground electrode was positioned in the forehead.

The VEP protocol was based in a 5-channel Espion E2 Electrophysiology System @ Diagnosys LLC and each participant underwent monocular on-off and pattern reversal stimulation, with a checkerboard stimulus of 60', with far vision refractive correction, when applicable.

Stimuli were presented at a contrast level of 100% on a 18-inch monitor, at a viewing distance of one meter. Voltage range was \pm -50 μ V and the signal was 1-100 Hz banded-pass filtered. The artifact rejection level was set at 5% below the range mentioned above.

An average waveform of 2 runs of 64 trials each was obtained and peak amplitudes for each recording were determined at the latency (~100ms) of the second voltage peak (C2).

Data Analysis

For the structural analysis, optical chiasm measurements were performed on reformatted images (sliced parallel to the optic quiasm) by two neuroradiology physicians blinded to diagnosis. Fig. 1 exemplifies the measurements: width of the optic chiasm - measured at its smallest aspect (a); Angle between the optic nerves - measured by drawing lines along the middle of the optic nerves (α); Angle between the optic tracts - measured by drawing lines along the middle of the optic tracts (β).

Although fMRI asymmetry, as well as VEP asymmetry, can be determined by visual inspection of the left eye response compared to that of the right eye, asymmetry indexes (AI) were used to quantify the degree of response lateralization and are calculated by comparing the areas activated in each hemisphere.

<u>VEP AI</u> – calculated using peak response amplitude (μ V) for each electrode, excluding Oz. We found the peak amplitudes from O1 and O2 electrodes to be more consistent, therefore those were the ones used for statistical analysis (Fig.2).

The peak amplitude for the right hemisphere electrodes ($R\mu V$) should be identical to the peak amplitude for the left hemisphere electrodes ($L\mu V$), for both right and left monocular fullfield stimulation of control subjects. Meanwhile, the mean peak amplitude should be higher for the left hemisphere electrodes in fullfield stimulation of the right albino eye and higher for the right hemisphere electrodes in fullfield stimulation of the left albino eye. Taking this into account:

- Assymmetry index for right eye (AI_OD) = $L\mu V/R\mu V+L\mu V$
- Assymmetry index for left eye (AI_OS) = $R\mu V/R\mu V+L\mu V$

<u>fMRI AI</u> – calculated using cortical activation at the occipital cortex area. We used the Neuro3D tool of the Siemens scanner terminal to address the responsive areas of the occipital cortex for each albino and control subjects. Analysis was performed at a t value threshold of 4 (p<0.00013), on 6 slices oriented by the calcarine sulcus, 6mm thick. Using the same paradigm as for the VEP asymmetry indexes:

- Assymmetry index for right eye (AI_OD) = LH/RH+LH
- Assymmetry index for left eye (AI_OS) = RH/RH+LH

AI should be around 0,5 for controls and close to 1 for albino subjects.

Statistical analyses were performed using a standard statistical package (SPSS 17-SPSS, Inc., Chicago, IL), using parametric and nonparametric procedures (when applicable), and ROC curves for the data on chiasmatic structure.

RESULTS

Reformatted images, in albino and control subjects, parallel to the optic nerves and tracts, showed differences in chiasm morphology (Fig.3). This correlates with the findings from Schmitz et al [16] of a X-shaped chiasm in albinos and control chiasms shaped like two back-to-back brackets:)(.

Chiasmatic mean width was lower in albinos compared to control subjects: 10.0 ± 1.2 mm x 12.7 ± 1.4 mm, p=0.002, Mann–Whitney U test, corroborating and extending the above mentioned study. However, the measured angles were not significantly different between groups.

Admitting that to a lower chiasm width corresponds a higher probability of the albino diagnosis, calculated ROC curve gives an area of 0,929 and a cut-off point at 11.375mm for a sensitivity and specificity of 85,7% and 78,6%, respectively.

With fMRI, in all 8 patients the albino pattern was identified, for both eyes, with variable degrees of miscrossing. Some albino subjects had a less pronounced decussation deviation which lead to some significant activation in the ipsilateral hemisphere (Fig.4), however this activation was in peripheric visual areas and did not affect the identification of the albino pattern nor the AI calculation.

On one of our albino subjects, the first one, we were not able to calculate the fMRI AI in such a way that it could be compared it with the others due to a different protocol. However, the albino pattern was also present (Fig.5), and lead to an unequivocal diagnose, while the VEP was inconclusive (VEP AI= 0,45).

We got a reliable VEP albino pattern in 5 of our albino subjects. This was determined by visual inspection of the left eye response compared to that of the right eye as shown in Figs. 6 and 7. fMRI was able to give a secure diagnose for the 3 subjects in which VEP was inconclusive (Fig.5 and 8). This led to a detection rate in this study of 100% with fMRI protocol and 62,5% with the VEP protocol.

The AI were calculated for each eye and then averaged within individual subjects. Just to confirm data from the literature, we also calculated the AI for controls. Results shown in Table 1.

Control	N	
Mean of IA VEP	2	0,45 +/- 0.01
Mean of IA fMRI	2	0.49 +/- 0.23
Albino		
Mean of IA VEP	8	0.54 +/- 0.10
Mean of IA fMRI	7	0.86 +/- 0.12

 Table 1
 Asymmetry indexes results for control and albino subjects obtained using VEP and fMRI

 protocols. Correlation between these methods means for the albino subjects was 0.524 (*ns*).

Wilcoxon Signed Ranks Test showed 7 positive ranks for mean fMRI AI superior to mean VEP AI, for the 7 total comparable cases.

DISCUSSION

As expected by modeled drawing of chiasm morphology based on the crossed temporal optic fibers, the morphologic conformation of the albino optic chiasm shows significant differences from the control. The albino optic chiasm is generally narrower and X-shaped whilst the control is wider and shaped like a two back-to-back brackets.

On what concerns the width of the chiasm our results are congruent with those obtained by Schmitz et al [16]. However, we did not find significant differences in the angles measured. This may have happened because of errors in measurement or differences in individual evaluation of angle insertion. The ROC curve cut-off point found proves this width based method to be useful in identifying albinism in suspected subjects.

In the fMRI study it was easy to discriminate the normal and albino pattern even in online analysis, even though some albino subjects had a less pronounced decussation deviation leading to some significant activation in the ipsilateral hemisphere. In these cases, the activation was in peripheral visual areas and correlated with the existence of some more peripheric temporal fibers with a normal trajectory. This wasn't difficult to discriminate and lead to no doubt in diagnosis.

In the VEP study visual analysis of waves was not a straight forward method to discriminating the albino and control patterns. We used the C2 peak of the pattern-onset experiment output for the average wave of each electrode to create a map of the topographical distribution of amplitudes in the scalp. This way was easy to identify the albino pattern, which required at least one amplitude peak to the contralateral hemisphere of the stimulated eye. The middle electrode (Oz) counted as null. Using this method we were able to diagnose 5 of our 8 albino subjects.

By calculation the AI, fMRI proves to be a more precise asymmetry detection method, which in this case is a good thing to expect from a diagnostic tool. The average AI obtained with fMRI for each subject was always superior to the obtained using VEP protocol. The AI obtained with VEP were not significantly different from the controls AI, probably because it has less spatial resolution.

CONCLUSIONS

Our study supports the observation that the atypical crossing of optic fibers in humans with albinism changes the configuration of the optic chiasm and that these subjects have a lower chiasmatic width when compared to controls. This structural study could be used as a first order assessment, to evaluate the probability of the albinism diagnosis and the need for further diagnostic investigation or in cases were a functional study is not possible.

Patients refer to be more comfortable and cooperative in the MRI machine than when sitting in from of a VEP monitor. Also we observed that fMRI does not require as much cooperation from the patient to archive a reliable result. fMRI is more expensive but it allows for a complete anatomical, structural and functional study in almost the same time as it takes to run a VEP test. Detection rate with fMRI is superior and more reliable.

Brain MRI and in particular fMRI can be used clinically in a time-efficient protocol for the individual diagnosis and characterization of abnormal development of visual organization of a pediatric albino population. Our study suggests it might be an advantageous alternative to the classical VEP neurophysiological method. When VEP are inconclusive, fMRI gives a clear result, with an immediate diagnosis which can be accessed even while the test is running online. It is sufficient to use fullfield stimulation to reach a result, making it possible to draw a quicker protocol.

ACKNOWLEDGMENTS

This work was supported by funds from the following COMPETE grant of the Foundation for Science and Technology of Portugal: PIC/IC/82986/2007, as well as by the National Brain Imaging Network of Portugal (BIN).

The authors are grateful to Carlos Ferreira and João Pedro Marques for technical assistance.

CONFLICT OF INTEREST

The authors declare that they have no conflict of interest.

REFERENCES

- Apkarian, P., & Shallo-Hoffmann, J. (1991). VEP projections in congenital nystagmus; VEP asymmetry in albinism: A comparison study. *IOVS*, *32*, 2653-2661.
- 2. Apkarian, P., Reits, D., Spekreijse, H., & Van Dorp, D. (1983). A decisive eletrophysiological test for human albinism. *Electroencephalography and clinical Neurophysiology*, *55*, 513-531.
- 3. Brodsky, M., Glasier, C., & Creel, D. (1993). Magnetic resonance imaging of the visual pathways in human albinos. *Journal of Pediatric Ophthalmology and Strabismus*, 30(6):382-5.
- 4. Dorey, S., Neveu, M., Burton, L., Sloper, J., & Holder, G. (2003). The clinical features of albinism and their correlation with visual evoked potentials. *Br J Ophthalmol*, 87, 767-772.
- Giménez, E., Lavado, A., Giraldo, P., & Montoliu, L. (2003). Tyrosinase gene expression is not detected in mouse brain outside the retinal pigment epithelium cells. *European Journal of Neuroscience*, 18, 2673-2676.
- Giménez, E., Lavado, A., Giraldo, P., Cozar, P., Jeffery, G., & Montoliu, L. (2004). A transgenic mouse model with inducible tyrosinase gene expression using the tetracycline (tet-on) system allows regulated rescue of abnormal chiasmatic projections found in albinism. *Pigment Cell Res* , 17, 363-370.
- GrØnskov, K., Ek, J., & Brondum-Nielsen, K. (2007). Oculocutaneous albinism. Orphanet Journal of Rare Diseases, 2:43.
- Hoffmann, M., Lorenz, B., Morland, A., & Schmidtborn, L. (2005). Misrouting of the optic nerves in Albinism: Estimation of the extent with visual evoked potencials. *IOVS*, 46 (10), 3892-3898.
- Hoffmann, M., Lorenz, B., Preising, M., & Seufert, P. (2006). Assessment of cortical visual field representations with multifocal VEPs in control subjects, patients with albinism, and female carriers of ocular albinism. *IOVS*, 47, 3195-3201.
- Hoffmann, M., Tolhurst, D., Moore, A., & Morland, A. (2003). Organization of the visual cortex in human albinism. *J Neurosci*, 23(26):8921-8930.

- Holder, G., Gale, R., Acheson, J., & Robson, A. (2009). Electrodiagnostic assessment in optic nerve disease. *Current Opinion in Neurology*, 22, 3-10.
- Morland, A., Hoffmann, M., Neveu, M., & Holder, G. (2002). Abnormal visual projection in a human albino studied with functional magnetic resonance imaging and visual evoked potencials. *J Neurol Neurosurg Psychiatry*, 72, 523-526.
- 13. Odom, J., Bach, M., Barber, c., Brigell, M., Marmor, M., Tormene, A., et al. (2004). Visual evoked potentials standard. *Documenta Ophthalmologica*, *108*, 115-123.
- Pott, J., Jansonius, N., & Kooijman, A. (2003). Chiasmal coefficient of flash and pattern visual evoked potencials for detection of chiasmal misrouting in albinism. *Documenta Ophthalmologica*, 106, 137-143.
- Rachel, R., Mason, C., & Beermann, F. (2002). Influence of tyrosinase levels on pigment accumulation in the retinal pigment epithelium and on the uncrossed retinal projection. *Pigment Cells Res*, 15, 273-281.
- Schmitz, B., Schaefer, T., Krick, C., Reith, W., Backens, M., & Käsmann-Kellner, B. (2003).
 Configuration of the Optic Chiasm in Humans with Albinism as Revealed by Magnetic Resonance Imaging. *IOVS*, 44 (1), 13-21.
- 17. von dem Hagen, E., Hoffmann, M., & Morland, A. (2008). Identifying human albinism: a comparison of VEP and fMRI. *IOVS*, 49 (1), 238-249.
- von dem Hagen, E., Houston, G., Hoffmann, M., & Morland, A. (2007). Pigmentation predicts the shift in the line of decussation in humans with albinism. *European Journal of Neuroscience*, 25, 503-511.
- von dem Hagen, E., Houston, G., Hoffmann, M., Jeffery, G., & Morland, A. (2005). Retinal abnormalities in human albinism translate into a reduction of grey matter in the occipital cortex. *European Journal of Neuroscience*, 22, 2475-2480.

IMAGES

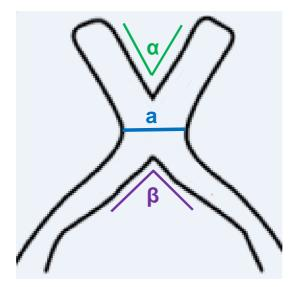

Fig.1 Chiasm measurements. A – chiasm width; α – anterior angle between optic nerves; β – posterior angle between optic tracts

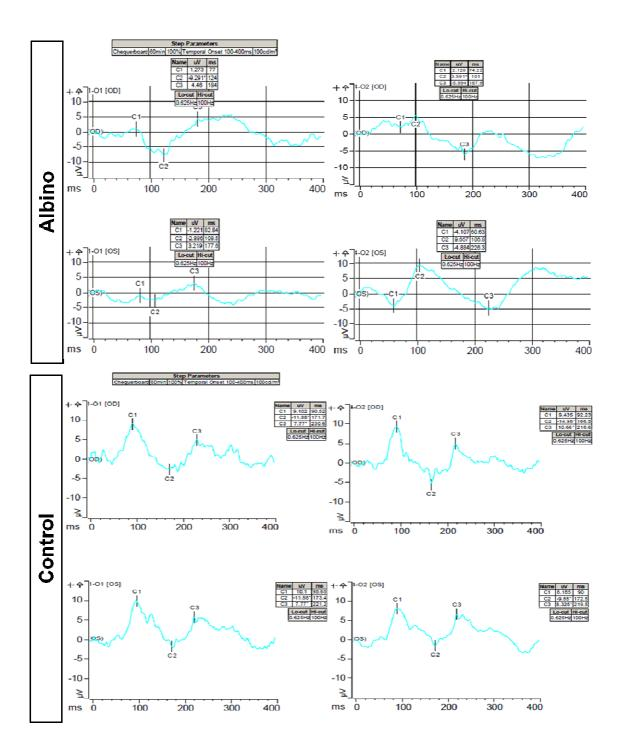

Fig.2 VEP recording of an albino and a control subject. Right eye (OD) and left eye (OS) stimulation. O1 – left side electrode; O2 – right side electrode

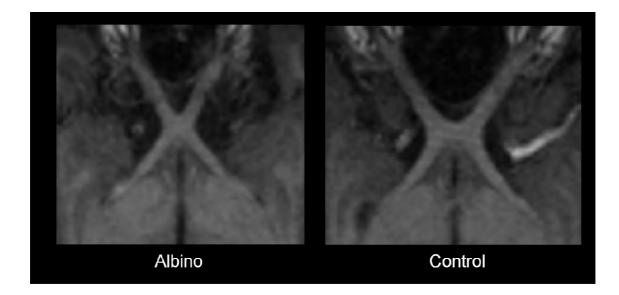

Fig.3 Structural T1 – weighted MRI illustrating morphological difference between the optical chiasm of representative albino and control subjects. Albino chiasm is narrower and X-shaped.

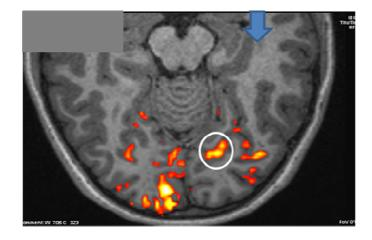

Fig.4 Visual fMRI peripheric ipsilateral activation map to right eye stimulation in albino subject, which correlates with the existence of some more peripheric temporal fibers with a normal trajectory. (white circle identifies the peripheric activation; blue arrow identifies right eye stimulation).

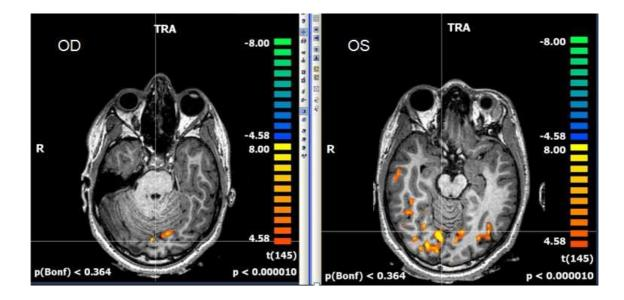

Fig.5 First albino subject who underwent hemifield stimulation. The asymmetry index was not calculated and compared to others because of difference in protocol but the albino pattern is present: right eye stimulation (OD) elicits left hemisphere activation and left eye stimulation (OS) elicits right hemisphere activation. One of the 3 cases were VEP's were inconclusive and the albino diagnosis was clear with fMRI.

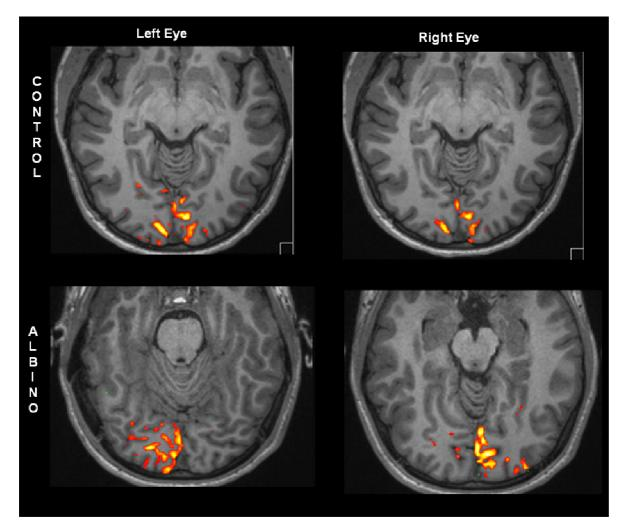

Fig.6 Visual fMRI activation maps in control and albino subject. Control activations are roughly symmetrical, while the albino shows predominant activation in the hemisphere contralateral to the stimulated eye.

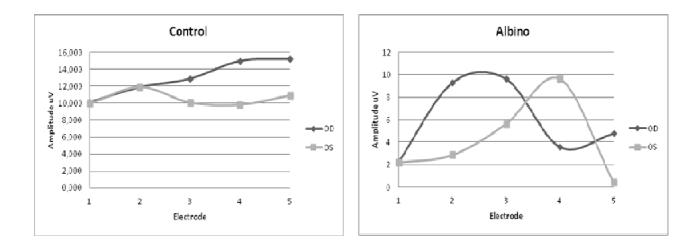

Fig. 7 VEP electrode peak amplitudes in control and albino subject. Control shows a pattern consistent with symmetrical activation in the occipital hemispheres in response to fullfield monocular stimulus. The albino shows a pattern of asymmetric response: right eye (OD) stimulation elicits a left hemisphere (electrode 2) amplitude peak; left eye (OS) stimulation elicits a right hemisphere (electrode 4) amplitude peak. Electrodes are numbered 1 through 5 from their location in the scalp, 1 being the far left, 3 the middle one (Oz), and 5 the far right.

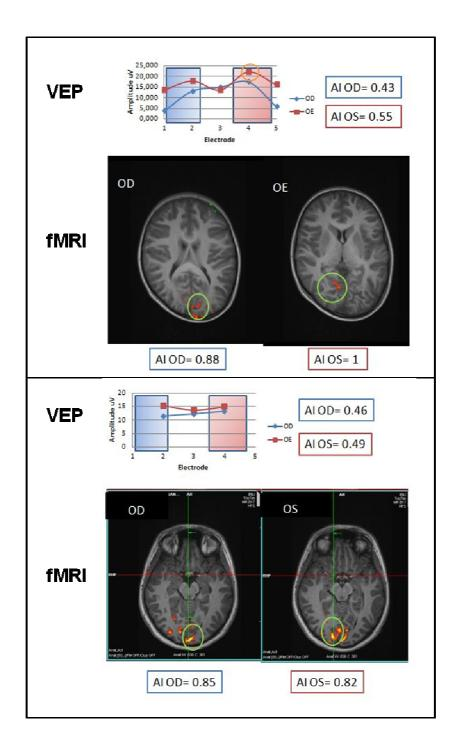

Fig.8 Two of the 3 cases were VEP's were inconclusive and the albino diagnose was clear with fMRI.

APPENDIX

This paper will be submitted for publication with The Journal of Neurology, therefore it was written

taking into account the guidelines below.

THE JOURNAL OF NEUROLOGY - INSTRUCTIONS FOR AUTHORS

TITLE PAGE

Title Page The title page should include: The name(s) of the author(s) A concise and informative title The affiliation(s) and address(es) of the author(s) The e-mail address, telephone and fax numbers of the corresponding author

Abstract

Please provide an abstract of 150 to 250 words. The abstract should not contain any undefined abbreviations or unspecified references.

Keywords

Please provide 4 to 6 keywords which can be used for indexing purposes.

TEXT

Text Formatting Manuscripts should be submitted in Word. Use a normal, plain font (e.g., 10-point Times Roman) for text. Use italics for emphasis. Use the automatic page numbering function to number the pages. Do not use field functions. Use tab stops or other commands for indents, not the space bar. Use the table function, not spreadsheets, to make tables. Use the equation editor or MathType for equations. Save your file in docx format (Word 2007 or higher) or doc format (older Word versions). Manuscripts with mathematical content can also be submitted in LaTeX.

Headings

Please use no more than three levels of displayed headings.

Abbreviations

Abbreviations should be defined at first mention and used consistently thereafter.

Footnotes

Footnotes can be used to give additional information, which may include the citation of a reference included in the reference list. They should not consist solely of a reference citation, and they should never include the bibliographic details of a reference. They should also not contain any figures or tables.

Footnotes to the text are numbered consecutively; those to tables should be indicated by superscript lower-case letters (or asterisks for significance values and other statistical data). Footnotes to the title or the authors of the article are not given reference symbols. Always use footnotes instead of endnotes.

Acknowledgments

Acknowledgments of people, grants, funds, etc. should be placed in a separate section before the reference list. The names of funding organizations should be written in full.

SCIENTIFIC STYLE

Generic names of drugs and pesticides are preferred; if trade names are used, the generic name should be given at first mention.

REFERENCES

Citation

Reference citations in the text should be identified by numbers in square brackets. Some examples: 1. Negotiation research spans many disciplines [3].

- 2. This result was later contradicted by Becker and Seligman [5].
- 3. This effect has been widely studied [1-3, 7].

Reference list

The list of references should only include works that are cited in the text and that have been published

or accepted for publication. Personal communications and unpublished works should only be mentioned in the text. Do not use footnotes or endnotes as a substitute for a reference list. The entries in the list should be numbered consecutively.

Journal article

Gamelin FX, Baquet G, Berthoin S, Thevenet D, Nourry C, Nottin S, Bosquet L (2009) Effect of high intensity intermittent training on heart rate variability in prepubescent children. Eur J Appl Physiol 105:731-738. doi: 10.1007/s00421-008-0955-8

Ideally, the names of all authors should be provided, but the usage of "et al" in long author lists will also be accepted:

Smith J, Jones M Jr, Houghton L et al (1999) Future of health insurance. N Engl J Med 965:325–329

Article by DOI

Slifka MK, Whitton JL (2000) Clinical implications of dysregulated cytokine production. J Mol Med. doi:10.1007/s00109000086

Book

South J, Blass B (2001) The future of modern genomics. Blackwell, London

Book chapter

Brown B, Aaron M (2001) The politics of nature. In: Smith J (ed) The rise of modern genomics, 3rd edn. Wiley, New York, pp 230-257

Online document

Cartwright J (2007) Big stars have weather too. IOP Publishing PhysicsWeb. http://physicsweb.org/articles/news/11/6/16/1. Accessed 26 June 2007

Dissertation

Trent JW (1975) Experimental acute renal failure. Dissertation, University of California

EndNote style (zip, 2 kB)

Always use the standard abbreviation of a journal's name according to the ISSN List of Title Word Abbreviations, see

www.issn.org/2-22661-LTWA-online.php

For authors using EndNote, Springer provides an output style that supports the formatting of in-text citations and reference list.

Authors preparing their manuscript in LaTeX can use the bibtex file spbasic.bst which is included in Springer's LaTeX macro package.

TABLES

All tables are to be numbered using Arabic numerals.

Tables should always be cited in text in consecutive numerical order.

For each table, please supply a table caption (title) explaining the components of the table.

Identify any previously published material by giving the original source in the form of a reference at the end of the table caption.

Footnotes to tables should be indicated by superscript lower-case letters (or asterisks for significance values and other statistical data) and included beneath the table body.

ARTWORK AND ILLUSTRATIONS GUIDELINES

For the best quality final product, it is highly recommended that you submit all of your artwork -

photographs, line drawings, etc. - in an electronic format. Your art will then be produced to the highest

standards with the greatest accuracy to detail. The published work will directly reflect the quality of the

artwork provided.

Electronic Figure Submission

Supply all figures electronically.

Indicate what graphics program was used to create the artwork.

For vector graphics, the preferred format is EPS; for halftones, please use TIFF format. MS Office files are also acceptable.

Vector graphics containing fonts must have the fonts embedded in the files.

Name your figure files with "Fig" and the figure number, e.g., Fig1.eps.

Line Art

Definition: Black and white graphic with no shading. Do not use faint lines and/or lettering and check that all lines and lettering within the figures are legible at final size. All lines should be at least 0.1 mm (0.3 pt) wide.

Scanned line drawings and line drawings in bitmap format should have a minimum resolution of 1200 dpi.

Vector graphics containing fonts must have the fonts embedded in the files.

Halftone Art

Definition: Photographs, drawings, or paintings with fine shading, etc. If any magnification is used in the photographs, indicate this by using scale bars within the figures themselves. Halftones should have a minimum resolution of 300 dpi.

Combination Art

Definition: a combination of halftone and line art, e.g., halftones containing line drawing, extensive lettering, color diagrams, etc. Combination artwork should have a minimum resolution of 600 dpi.

Color Art

Color art is free of charge for online publication.

If black and white will be shown in the print version, make sure that the main information will still be visible. Many colors are not distinguishable from one another when converted to black and white. A simple way to check this is to make a xerographic copy to see if the necessary distinctions between the different colors are still apparent. If the figures will be printed in black and white, do not refer to color in the captions. Color illustrations should be submitted as RGB (8 bits per channel).

Figure Lettering

To add lettering, it is best to use Helvetica or Arial (sans serif fonts).

Keep lettering consistently sized throughout your final-sized artwork, usually about 2–3 mm (8–12 pt).

Variance of type size within an illustration should be minimal, e.g., do not use 8-pt type on an axis and 20-pt type for the axis label.

Avoid effects such as shading, outline letters, etc.

Do not include titles or captions within your illustrations.

Figure Numbering

All figures are to be numbered using Arabic numerals.

Figures should always be cited in text in consecutive numerical order.

Figure parts should be denoted by lowercase letters (a, b, c, etc.).

If an appendix appears in your article and it contains one or more figures, continue the

consecutive numbering of the main text. Do not number the appendix figures, "A1, A2, A3, etc." Figures in online appendices (Electronic Supplementary Material) should, however, be numbered separately.

Figure Captions

Each figure should have a concise caption describing accurately what the figure depicts. Include the captions in the text file of the manuscript, not in the figure file.

Figure captions begin with the term Fig. in bold type, followed by the figure number, also in bold type.

No punctuation is to be included after the number, nor is any punctuation to be placed at the end of the caption.

Identify all elements found in the figure in the figure caption; and use boxes, circles, etc., as coordinate points in graphs.

Identify previously published material by giving the original source in the form of a reference citation at the end of the figure caption.

Figure Placement and Size

When preparing your figures, size figures to fit in the column width.

For most journals the figures should be 39 mm, 84 mm, 129 mm, or 174 mm wide and not higher than 234 mm.

For books and book-sized journals, the figures should be 80 mm or 122 mm wide and not higher than 198 mm.

Permissions

If you include figures that have already been published elsewhere, you must obtain permission from the copyright owner(s) for both the print and online format. Please be aware that some publishers do not grant electronic rights for free and that Springer will not be able to refund any costs that may have

occurred to receive these permissions. In such cases, material from other sources should be used.

Accessibility

In order to give people of all abilities and disabilities access to the content of your figures, please make sure that

All figures have descriptive captions (blind users could then use a text-to-speech software or a text-to-Braille hardware)

Patterns are used instead of or in addition to colors for conveying information (color-blind users would then be able to distinguish the visual elements) Any figure lettering has a contrast ratio of at least 4.5:1

ELECTRONIC SUPPLEMENTARY MATERIAL

Springer accepts electronic multimedia files (animations, movies, audio, etc.) and other supplementary files to be published online along with an article or a book chapter. This feature can add dimension to the author's article, as certain information cannot be printed or is more convenient in

electronic form.

Submission

Supply all supplementary material in standard file formats.

Please include in each file the following information: article title, journal name, author names; affiliation and e-mail address of the corresponding author.

To accommodate user downloads, please keep in mind that larger-sized files may require very long download times and that some users may experience other problems during downloading.

Audio, Video, and Animations Always use MPEG-1 (.mpg) format.

Text and Presentations

Submit your material in PDF format; .doc or .ppt files are not suitable for long-term viability. A collection of figures may also be combined in a PDF file.

Spreadsheets

Spreadsheets should be converted to PDF if no interaction with the data is intended. If the readers should be encouraged to make their own calculations, spreadsheets should be submitted as .xls files (MS Excel).

Specialized Formats

Specialized format such as .pdb (chemical), .wrl (VRML), .nb (Mathematica notebook), and .tex can also be supplied.

Collecting Multiple Files

It is possible to collect multiple files in a .zip or .gz file.

Numbering

If supplying any supplementary material, the text must make specific mention of the material as a citation, similar to that of figures and tables. Refer to the supplementary files as "Online Resource", e.g., "... as shown in the animation (Online Resource 3)", "... additional data are given in Online Resource 4". Name the files consecutively, e.g. "ESM_3.mpg", "ESM_4.pdf".

Captions

For each supplementary material, please supply a concise caption describing the content of the file.

Processing of supplementary files

Electronic supplementary material will be published as received from the author without any conversion, editing, or reformatting.

Accessibility

In order to give people of all abilities and disabilities access to the content of your supplementary files,

please make sure that

The manuscript contains a descriptive caption for each supplementary material Video files do not contain anything that flashes more than three times per second (so that users prone to seizures caused by such effects are not put at risk)

INTEGRITY OF RESEARCH AND REPORTING

Ethical standards

Manuscripts submitted for publication must contain a statement to the effect that all human studies have been approved by the appropriate ethics committee and have therefore been performed in accordance with the ethical standards laid down in the 1964 Declaration of Helsinki. It should also be stated clearly in the text that all persons gave their informed consent prior to their inclusion in the study. Details that might disclose the identity of the subjects under study should be omitted. The editors reserve the right to reject manuscripts that do not comply with the above-mentioned requirements. The author will be held responsible for false statements or failure to fulfill the abovementioned requirements.

Conflict of interest

Authors must indicate whether or not they have a financial relationship with the organization that sponsored the research. This note should be added in a separate section before the reference list. If no conflict exists, authors should state: The authors declare that they have no conflict of interest. Both statements have also to be sent to the Editor-in-Chief together with the original manuscript when this is submitted. The forms can be downloaded at the end of this paragraph. They have to be filled-in, printed, signed, scanned and uploaded as "Supplementary Material" to the original manuscript files.